

MEDICAL EXAMINATION RECORD

Annual Physical Examination

Pre-Employment

Last Name VERCARRA First Name CRISTINA M.I. REYNA Date 3/14/2020
 Address SMT-06, TAYUD COMSOJACION CERVA Age 41 Civil Status M Sex F
 Place of Birth Dagupan, Pangasinan Date of Birth 12/20/1978 Insurance Provider _____
 Occupation Acctg. Officer Name of Company IPLOY INC Tel./ Mobile no. 09193107844

PHYSICAL EXAMINATION

Temp.: 35.4 °C PR: 74 bpm RR: 15 bpm BP: 90/120 mmHg Ht: 151 cm Wt: 52.7 kgs
 Visual Acuity: Right Eye: 20/25-1 Left Eye: 20/25-1 BMI: 23.1 Underweight: Overweight:
 (with/without eyeglasses) Normal weight: Obese:

MEDICAL HISTORY

Past Medical History: None
 Family History: None
 Previous Hospitalization: None
 Menstrual History: 14 y.o Parity 04P4 LMP: 3-5-20 Contraceptive Use: none
regular - 3 dpx

Review of Systems	Normal	FINDINGS	Review of Systems	Normal	FINDINGS
Head & Scalp	<input checked="" type="checkbox"/>		Lungs	<input checked="" type="checkbox"/>	
Eyes & Ears	<input checked="" type="checkbox"/>		Heart	<input checked="" type="checkbox"/>	
Skin / Allergy	<input checked="" type="checkbox"/>		Abdomen	<input checked="" type="checkbox"/>	
Nose & Sinuses	<input checked="" type="checkbox"/>		Genitals	<input checked="" type="checkbox"/>	
Mouth / Teeth / Tongue	<input checked="" type="checkbox"/>		Extremities	<input checked="" type="checkbox"/>	
Neck / Nodes	<input checked="" type="checkbox"/>		Reflexes	<input checked="" type="checkbox"/>	
Check / Breast	<input checked="" type="checkbox"/>		BPE		
			Rectal		

LABORATORY	Normal	FINDINGS	Review of Systems	Normal	FINDINGS
Chest x-Ray	<input checked="" type="checkbox"/>		ECCG		
CBC	<input checked="" type="checkbox"/>		Other Procedures	<u>NA</u>	
Urinalysis	<input checked="" type="checkbox"/>				
Fecalalysis					
Drug Test	<u>NA</u>				

I certify that I have examined and found the employee to be physically fit Unfit for employment.

Classification:

- CLASS A Physically fit for all types of work
- CLASS B Physically fit for all types of work
Has minor ailment/ defect. Easily curable or offers no handicap to applied.
 Needs treatment/ correction _____
 Treatment optional for: _____
- CLASS C Physically fit for less strenuous type of work. Has minor ailments/defects.
Easily curable or offers no handicap to job applied.
 Needs treatment/ correction _____
 Treatment optional for: _____
- CLASS D Employment at the risk and discretion of the management
- CLASS E Unfit for employment
- PENDING For further evaluation of: _____

Remarks:

[Signature]
Patient's Signature

Date Examined

[Signature] M.D.
Medical Examiner
License No. 130117



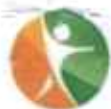

Medgruppe Polyclinics & Diagnostic Center, Inc.

IMMEDIATE MEDICAL AND DENTAL CARE CENTER

2nd Level, APM Centralis, A. Soriano Jr. Ave., N.R.A.
Mabolo, Cebu City, 6000 Philippines
Tel Nos. (032) 232-2273 * (032) 266-3246

LABORATORY DEPARTMENT

License TO OPERATE No. : 07-065-17-AS-2

No.: 181147 SO No.: 00795707
 Name: VERGARA, CRISTINA RETUYA Age: 41 yrs. Date: 03/16/2020
 Physician: _____ Sex: FEMALE
 Company: IPLOY INC., Patient Status: _____
 Charge To: PATIENT

URINALYSIS

MACROSCOPIC:

Color	<u>Dark Yellow</u>
Appearance	<u>Hazy</u>
pH	<u>6.0</u>
Specific Gravity	<u>1.020</u>
Glucose	<u>Negative</u>
Protein	<u>Negative</u>

MICROSCOPIC:

RBC / hpf	<u>0-2</u>
WBC / hpf	<u>1-3</u>
Epith. Cells / hpf	<u>Moderate</u>
Casts	_____
Mucus Threads	<u>Few</u>
Bacteria	<u>Moderate</u>
Crystals	_____
Amorphous (Urates)	<u>Moderate</u>
Amorphous (PO ₄)	_____

MISCELLANEOUS:

Pregnancy Test	<u>N/A</u>
----------------	------------

OTHERS:

NOTE:

LEDA BETH S. BETAGANSO, RMT
 Medical Technologist
 Lic. No. 0088325

PETER S. AZNAR, M.D., F.P.S.P.
 Pathologist
 PRC #72410



Medgruppe Polyclinics & Diagnostic Center, Inc.

IMMEDIATE MEDICAL AND DENTAL CARE CENTER

2nd Level, APM Centrale, A. Soriano Jr. Ave., N.R.A.

Mabolo, Cebu City, 6000 Philippines

Tel Nos. (032) 232-2273 * (032) 266-3245

www.Medgruppe.Com

DOH-POEA-MARINA ACCREDITED NO. RLS-584-08-04

Patient Name:	VERGARA, CRISTINA RETUYA	X-Ray No./Case No.:	20-06056				
Date of Birth:	12/20/1978	Age:	41	Sex:	FEMALE	Date:	MAR 14,2020
Company:	IPLOY INC.,	Examination/Procedure:	CHEST PA				
Referred by:	IPLOY INC.,	Service Order No.:	0000795707				

X-RAY REPORT

FINDINGS:

Both lung fields are essentially clear. The heart is normal in size, shape and position. The trachea is in the midline. Both hemidiaphragm and lateral recesses are sharp and distinct. The osseous thoracic cage reveals no significant bony abnormality.

REMARKS:

NO SIGNIFICANT CARDIOPULMONARY FINDINGS.

Finding is based on radiographic interpretation. Clinical correlation is suggested.


PATRICK IAN DUMALAGAN

Encoder


FRANCO ALEJANDRO-SORIANO, MD FPCR

Radiologist

Date printed: 3/14/2020



SI012078
67

DEPARTMENT OF HEALTH
MEDICAL CARE POLYCLINICS AND DIAGNOSTIC CENTER, INC.
2L APM CENTRALE MALL, SORIANO AVENUE, MABOLO, CEBU CITY, CEBU

Phone Number 232-2273

DRUG TEST REPORT

CCF No: 202003140035
Name: VERGARA, CRISTINA RETUYA
Birthdate: 12/20/1978 Age: 41 Gender: F

Transaction Date Time: 3/16/2020 8:40:00AM
Report Date Time: 3/16/2020 1:40:15PM

Test Method TEST KIT

Purpose
Private Employment

Requesting Parties
IPLOY

Result

Drug/Metabolite	Result	Remarks
METHAMPHETAMINE	NEGATIVE	
TETRAHYDROCANNABINOL	NEGATIVE	

Test Conducted By

Approved By

67

JEZEBEL C. CAPIROL-CURATIVO

Analyst

DR. PETER SAMSON AZNAR

86

Head of Laboratory

Valid Within 12 Month/s from Transaction Date

This is a DOH-DDB IDTOMIS generated report

PRIME CARE CEBU